Male

#21

Vent. rate	21	BPM
PR interval	*	ms
QRS duration	108	ms
QT/QTc	772/456	ms
P-R-T axes	* 71	84

54 year old male admitted being admitted for chest pain, who suddenly becomes unconscious while in ED



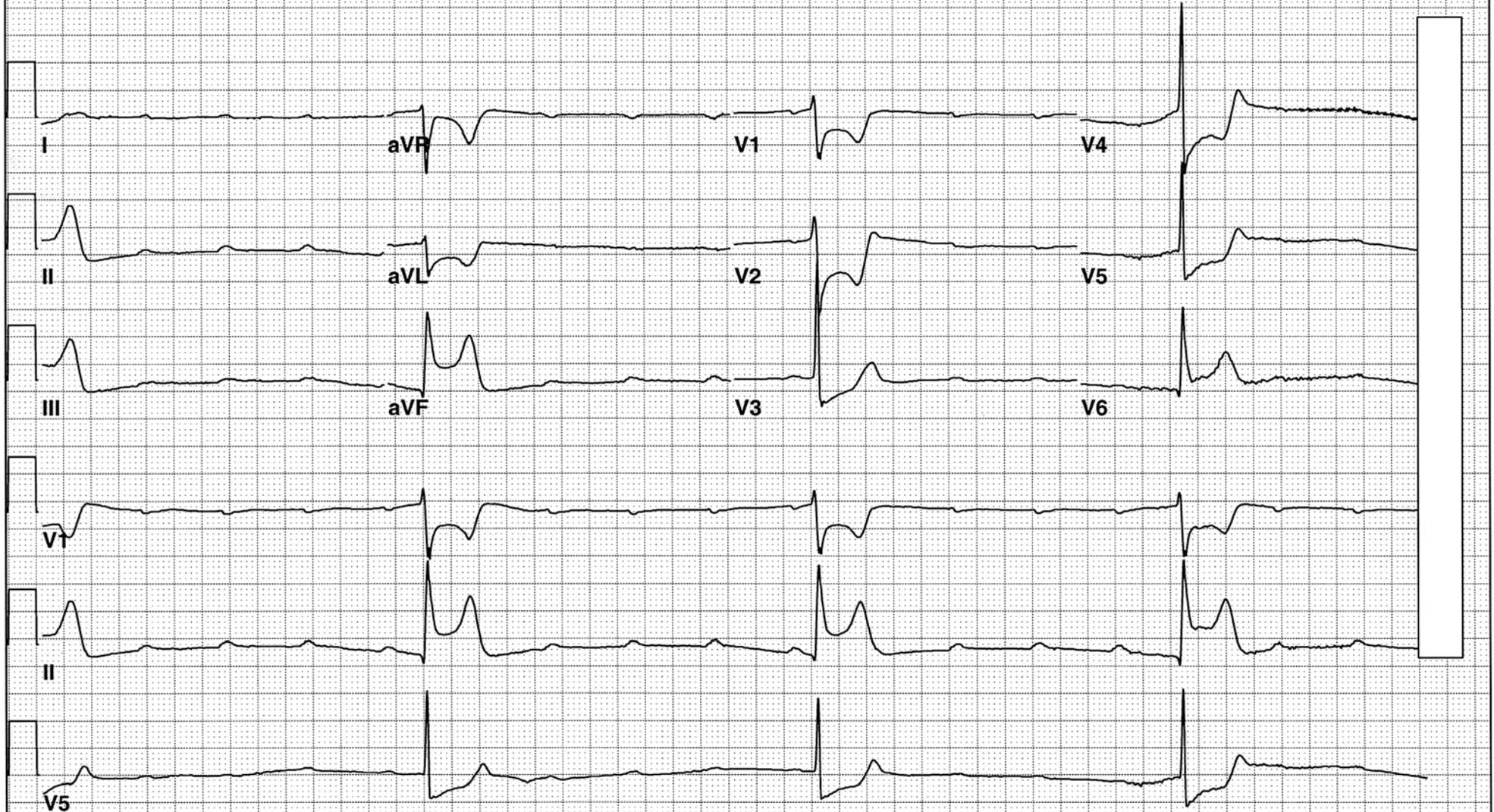

25mm/s 10mm/mV 100Hz 005B 12SL 250

EKG #21

Complete Heart Block

Acute Injury-Inferior & Lateral

Posterior injury or reciprocal anterior change

Bezold-Jarisch Reflex

**Bradycardia and hypotension
usually with inferior MI's**

Associated nausea and vomiting

**Vagally mediated cholinergic and
endogenous adenosine release.**