45 yr
Male
66in
Caucasian
160lb

Vent. rate 115 BPM
PR interval 128 ms
QRS duration 148 ms
QT/QTc 376/520 ms
P-R-T axes 66 64 -91

45 year old male with heart disease, fever and palpitations

#15



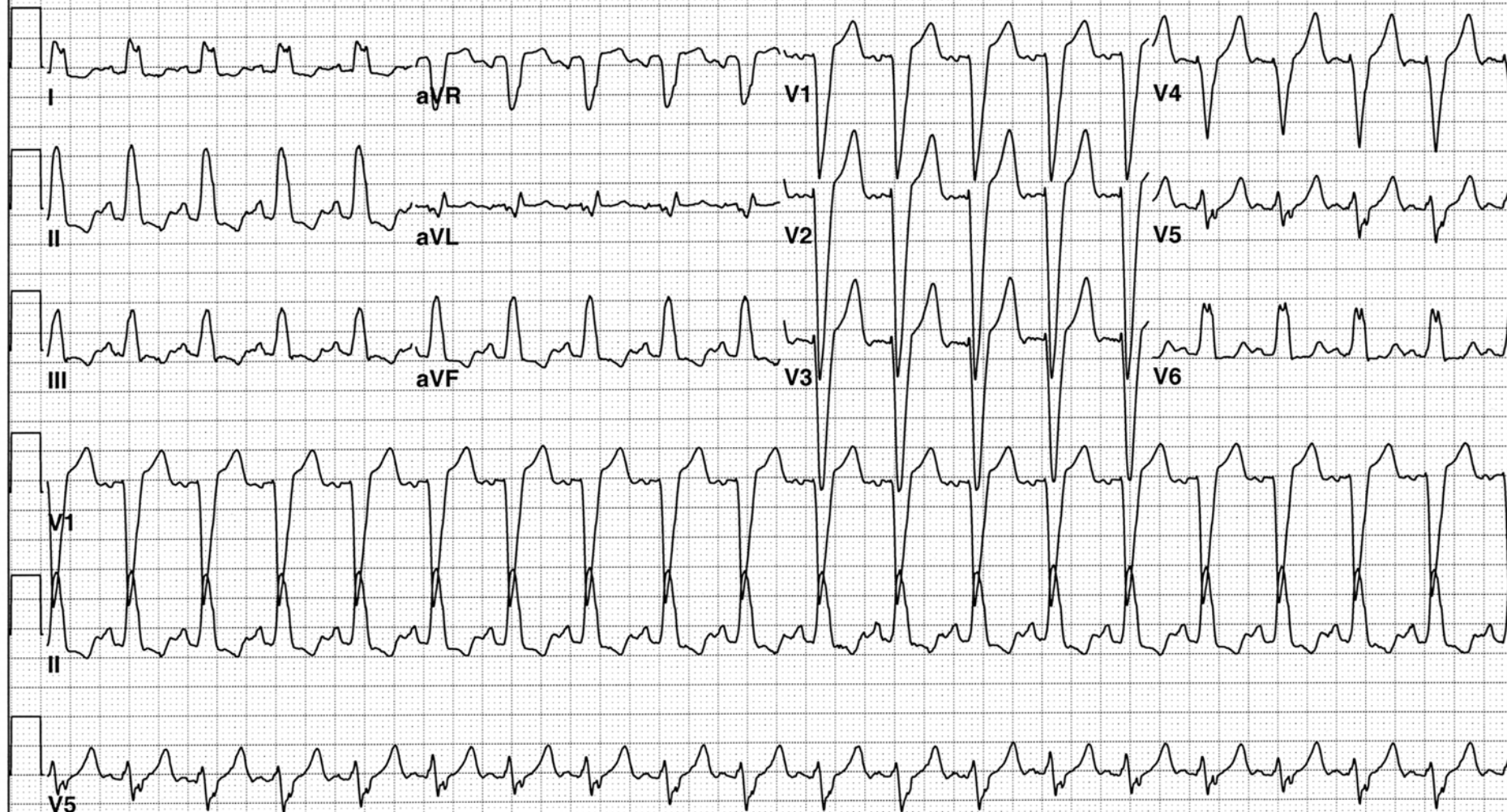

25mm/s 10mm/mV 100Hz 005B 12SL

EKG #15

Sinus tachycardia

LBBB

(Prolonged QT not noted by 12 SL)
