62 yr
Male
71in
Caucasian
187lb

Vent. rate	73	BPM
PR interval	208	ms
QRS duration	92	ms
QT/QTc	368/405	ms
P-R-T axes	71 54	-6

62 year old male with recurrent ventricular tachycardia and peripheral edema.

#15



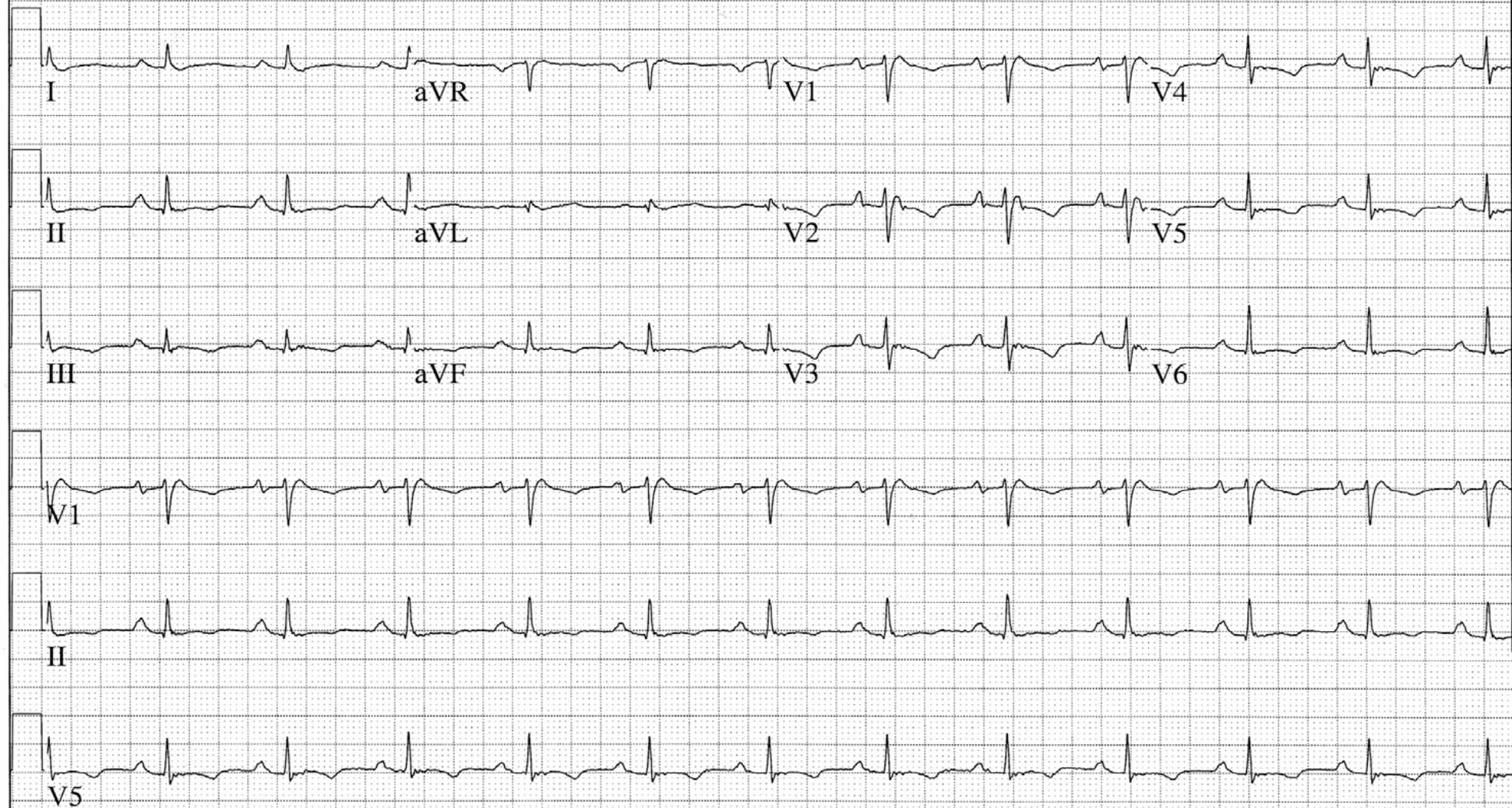

25mm/s 10mm/mV 150Hz 005E 12SL 233

EKG #15
NSR
ARVD

ARVD

Epsilon Waves

QRS > 110 msec

T Wave inverted V1-V4

Localized prolongation of V1-V3



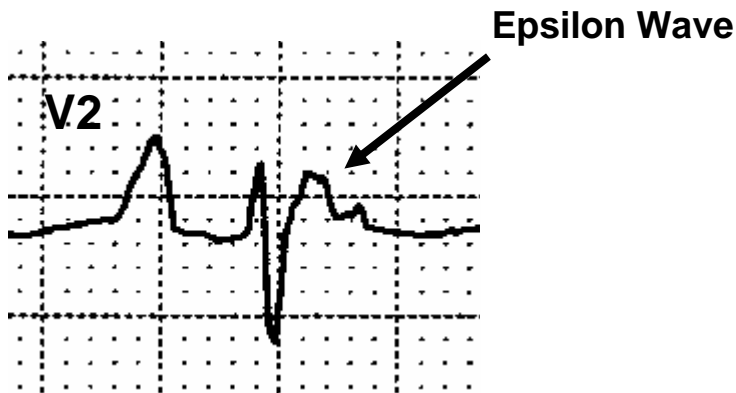

ARVD

**Arrhythmogenic Right Ventricular
Dysplasia**

All the same, synonyms?

- 1. ARVD (Acquired)**
- 2. Brugada syndrome (Inherited)**
- 3. Uhl Anomaly (Childhood)**
- 4. Right ventricular outflow tract (RVOT) tachycardia**

**ARVD encompasses a large spectrum of
diseases with similar clinical
presentations and histological features**