#14

Vent. rate 58 BPM  
PR interval 172 ms  
QRS duration 104 ms  
QT/QTc 444/436 ms  
P-R-T axes 7 52 101

60 year old male with 90 minutes of 10/10 chest pain.  
History of MI last year.



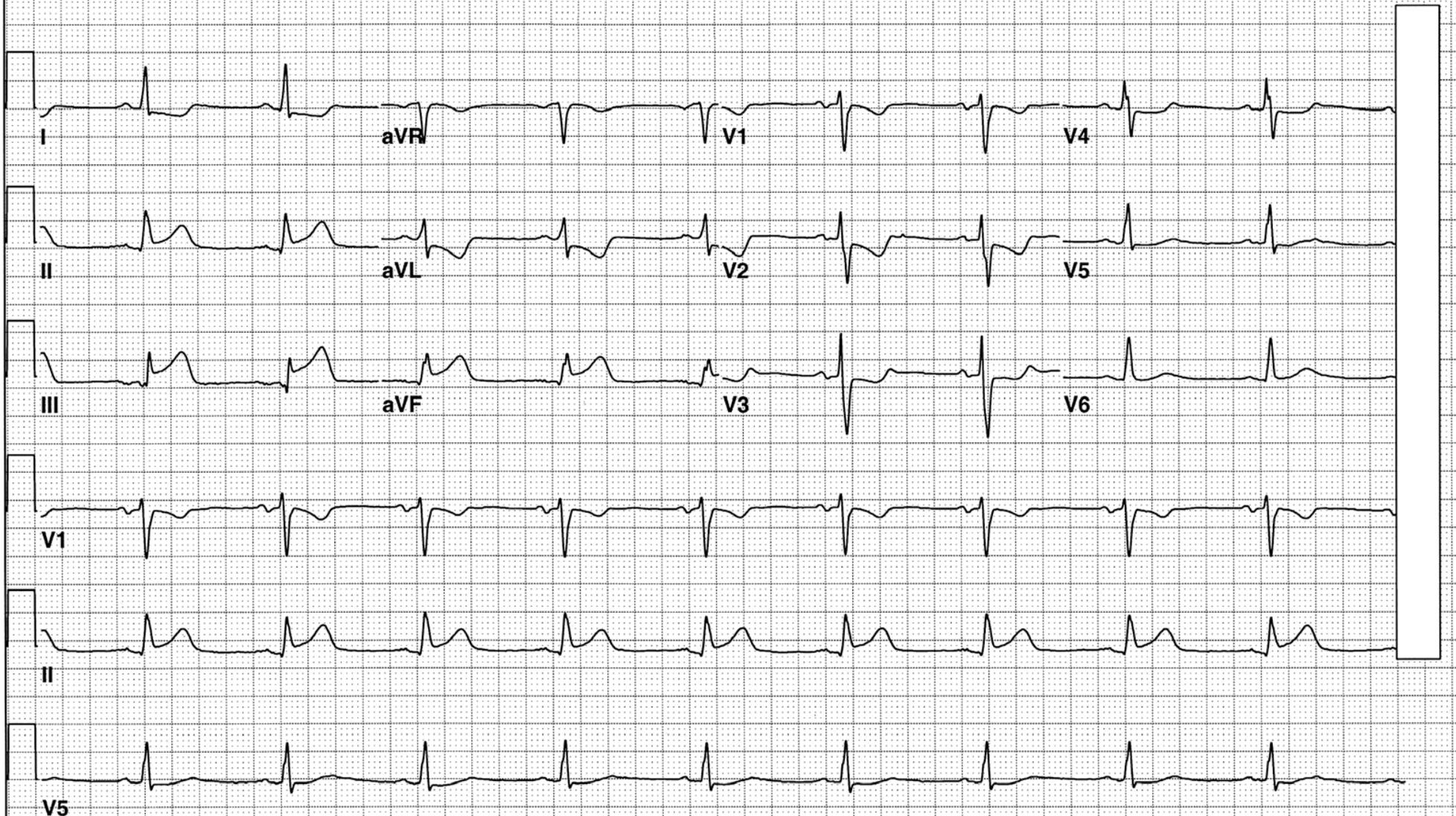

**EKG #14**

**Sinus Bradycardia**

**Inferior Injury/Infarct**

**Anterolateral ST elevation (either reciprocal changes or posterior injury)**

