35 yr
Male
72in
Caucasian
185lb
Loc:9

#13

Vent. rate	84	BPM
PR interval	124	ms
QRS duration	116	ms
QT/QTc	392/463	ms
P-R-T axes	61 -19	59

35 year old male with history of tachycardias



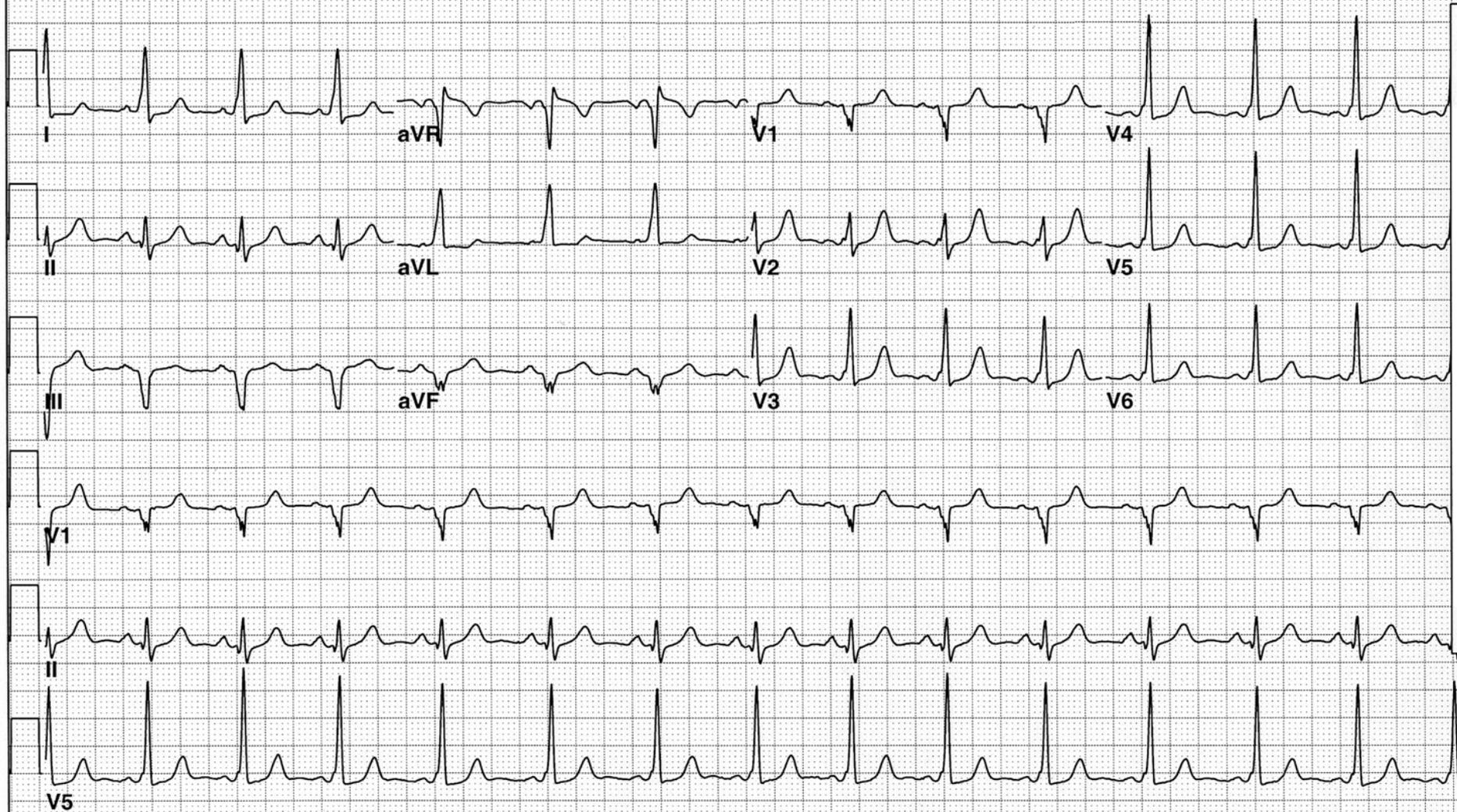

EKG #13

NSR

WPW

“Pseudo Q waves Inferior”

Wolff-Parkinson White

WPW

- Delta Waves: Slurred Initial QRS
- PR , 0.12
- Wide QRS
- Secondary ST, T Changes
- “Pseudo infarct Patterns”

P Bumping into QRS is WPW



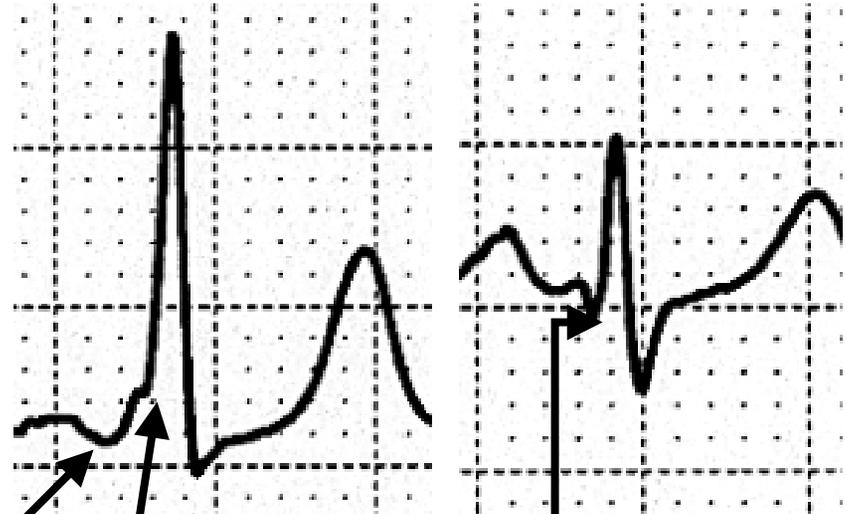

Delta Waves

**Inverted Delta Waves,
Pseudo-Infarct Q's**