73 yr
Female Caucasian

Vent. rate 56 BPM
PR interval 164 ms
QRS duration 132 ms
QT/QTc 476/459 ms
P-R-T axes 66 46 164

#9

73 year old female with congestive heart failure
and severe hypertension



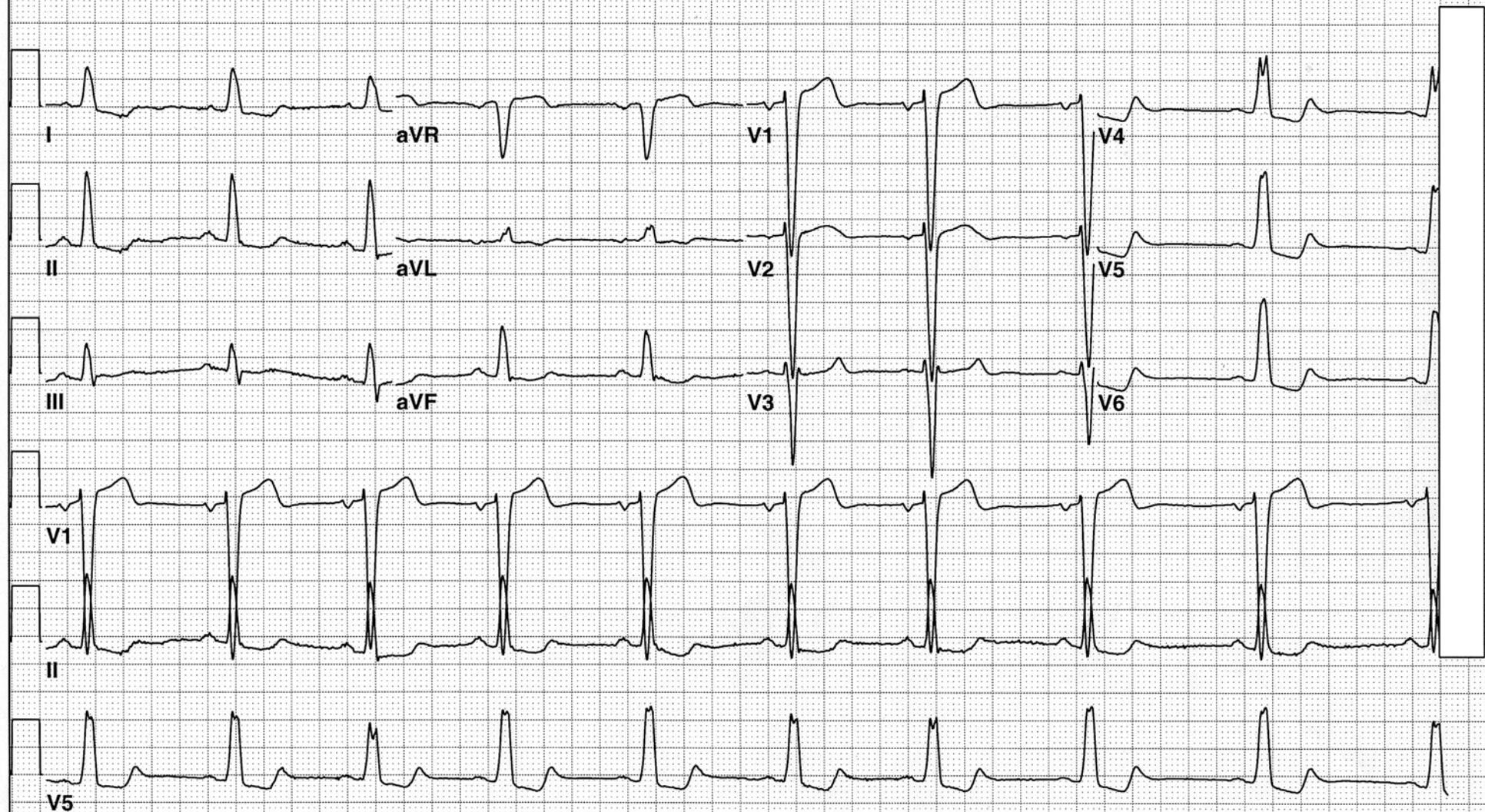

25mm/s 10mm/mV 100Hz 005B 12SL 78

EKG #9

Sinus bradycardia

LAE

LBBB

LBBB

Left Bundle Branch Block

LBBB

- Monophasic R in I, V5, V6
- Absent Q's I, V5, V6
- QRS Duration > 120 ms
- ST, T Opposite Terminal QRS

