85 yr
Male Caucasian

Vent. rate	76	BPM
PR interval	172	ms
QRS duration	136	ms
QT/QTc	388/436	ms
P-R-T axes	73 51 60	

85 year old chronic asthmatic

#8



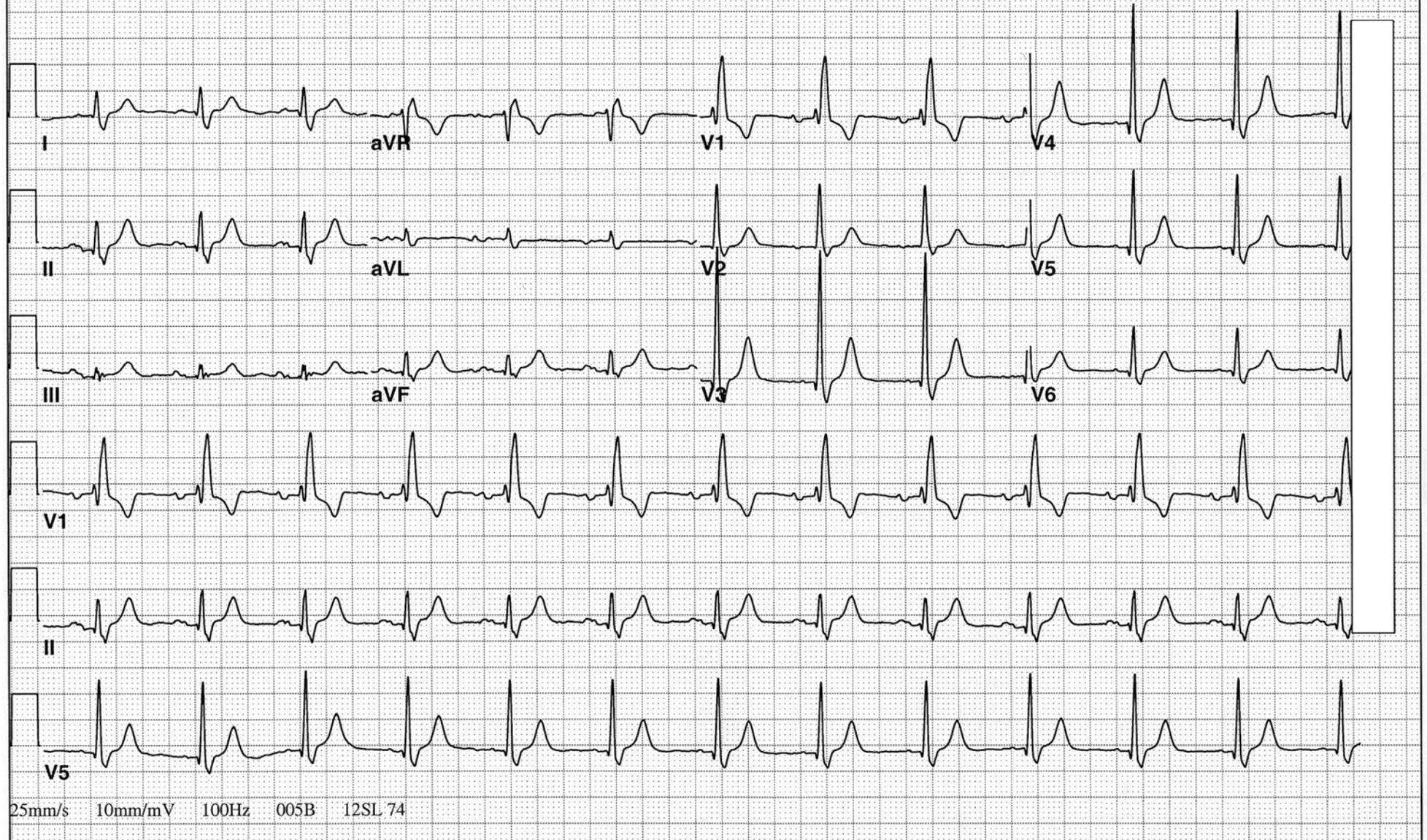

EKG #8

NSR

RBBB

Anterior MI, Old

Right Bundle Branch Block

RBBB

- RSR' in V1 (“Rabbit Ears”) also just QR or just R waves
- QRS Duration > 120 ms
- Wide S in V5, V6
- ST, T Opposite Terminal QRS



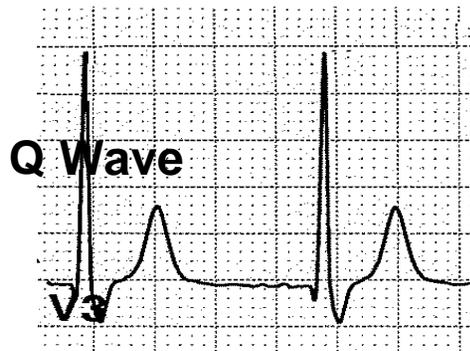

Old Anterior MI

Any size Q wave in V3 is consistent with this diagnosis

RRRR

