65 yr  
Male  
74in 220lb

Vent. rate 132 BPM  
PR interval 136 ms  
QRS duration 84 ms  
QT/QTc 292/433 ms  
P-R-T axes 76 -177 74

#7

65 year old smoker with dyspnea and fast heart rate



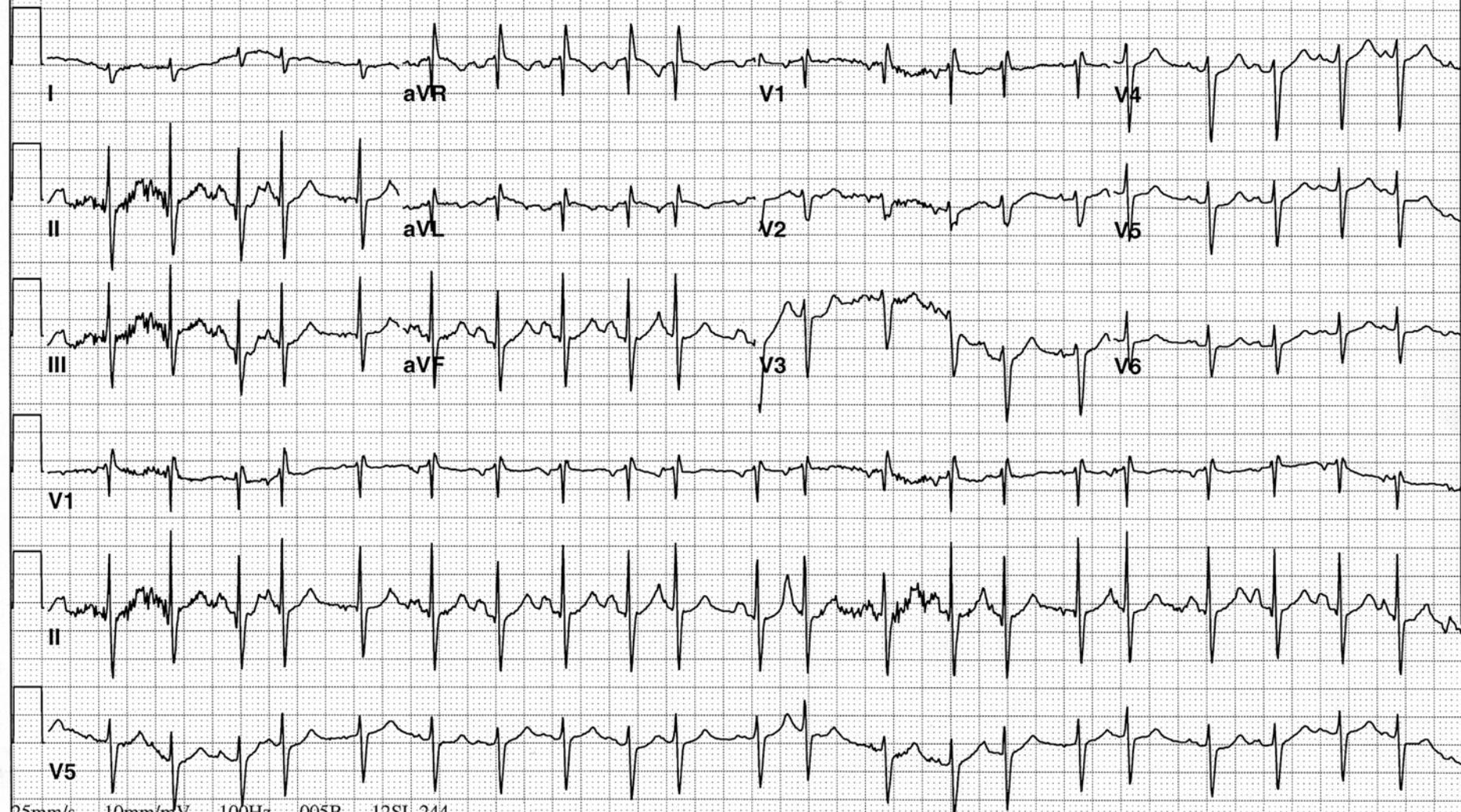

**EKG #7**

**MAT**

**RVH (Type III Pattern. S >R in V6)**

**Right Axis Deviation & RSR'**

**Pulmonary Disease Pattern**

---

**Multifocal Atrial Tachycardia**

**MAT**

- 3 Different P waves
- No Dominant Atrial Rhythm
- Variable R-R, P-P Intervals

**Pulmonary Disease Pattern**

- S waves - S-I, S-II, S-III
- With R/S Ratio < 1