21 yr  
Male Caucasian

#6

Vent. rate	72	BPM
PR interval	140	ms
QRS duration	90	ms
QT/QTc	360/394	ms
P-R-T axes	33 53 43	

21 year old male with severe chest pain and flu



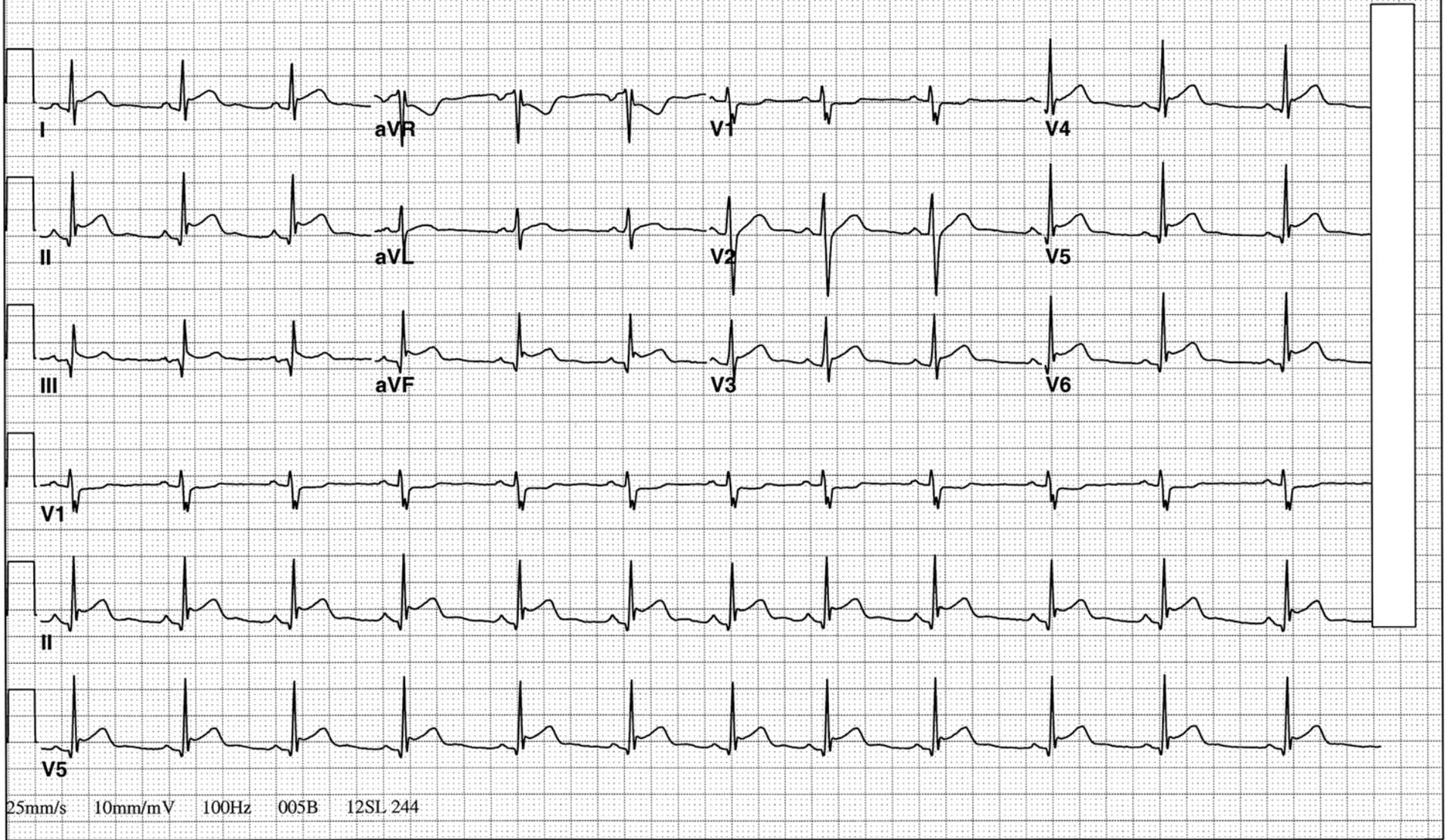

**EKG #6**

**NSR**

**Acute Pericarditis**

**(Not LVH due to Age)**

---

**Acute Pericarditis**

**Early**

- **ST Elevations (Diffuse)  
(Leads I & II not ischemia)**
- **PR Depression**
- **ST Segment Concave**
- **aVR -"Upside Down Lead!!"  
PR Elevation, ST Depression**
- **ST/T > 25%**
- **Most Prominent: V5, V6, I, II**

**Later**

- **Later T wave inversions**